Attachment

The detention depicted below represents animals less than 30 months of age.

Full set of 8 temporary teeth on young calf.



Full set of 8 temporary teeth, at about 15 months of age



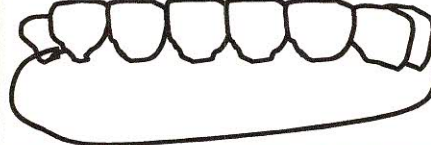

Erupting first set of permanent incisor.



Erupted first set of permanent incisor.



Temporary incisors



Erupting third permanent incisor, top of tooth **NOT** above gum line, animal less than 30 months of age.